Cráneo de Canis (vistas dorsal y ventral)

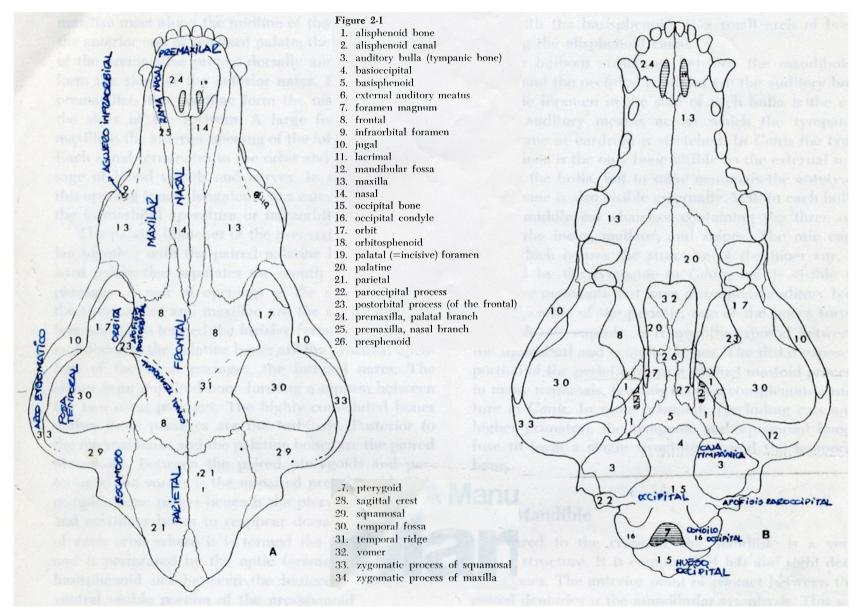

Figure 2-1 1. alisphenoid bone 2. alisphenoid canal 3. auditory bulla (tympanic bone) 4. basioccipital 5. basisphenoid 6. external auditory meatus 7. foramen magnum 8. frontal 9. infraorbital foramen 10. jugal 11. lacrimal 12. mandibular fossa 13. maxilla 14. nasal 15. occipital bone 16. occipital condyle 17. orbit 18. orbitosphenoid 19. palatal (=incisive) foramen 20. palatine 21. parietal 22. paroccipital process 24. premaxilla, palatal branch 25. premaxilla, nasal branch 26. presphenoid

7. pterygoid

Cráneo de *Canis* (vista lateral)



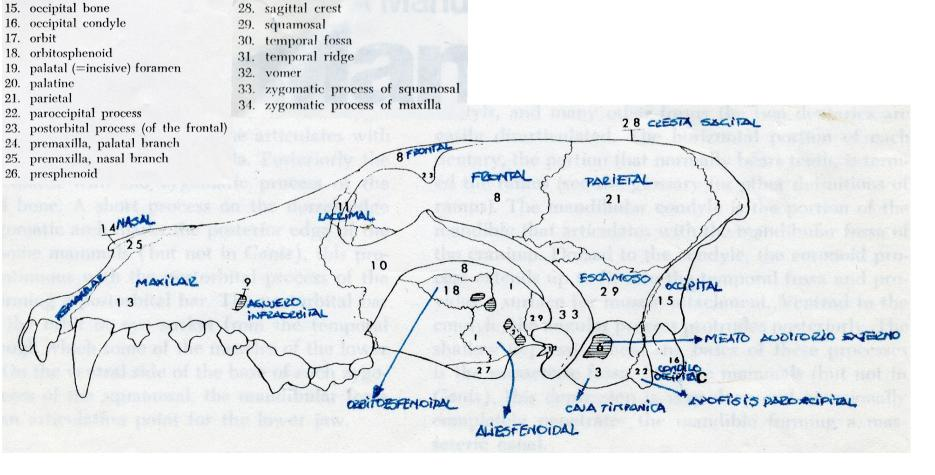

Cráneo (vista lateral)

